CASE REPORT

Open Access

Large intracranial supratentorial tuberculoma imitating as a malignant lesion: a case report



Shashin N. Vyas^{1*} and Jitender Shekhawat¹

Abstract

Background CNS TB roughly correlates to 1–10% of all intracranial tumors. The spectrum of CNS-TB is wide and can present as tuberculous meningitis, tubercular abscess, tuberculoma, or hypertrophic pachymeningitis. Tuberculomas are usually located at the corticomedullary junction and periventricular region, as expected for hematogenous dissemination. They are mostly infratentorial in children and supratentorial in adults. They may present months to years after infection.

Observations Here we have a 55-year-old female who presented with a history of headaches, sudden loss of consciousness, and seizures. Initial imaging showed a right parietal mass lesion appearing to be malignant on initial imaging which had a significant mass effect and midline shift. The patient was operated on for the same and histopathology showed chronic granulomatous lesion and tissue staining s/o tuberculosis.

Lessons So a diagnostic option for infective etiology should be kept even for an intracranial supratentorial mass lesion.

Keywords Intracranial, Tuberculoma, Malignant, Supratentorial, Case reports

Background

According to the 2017 Global Tuberculosis Report, India had an estimated 2,800,000 cases of TB or nearly 25% of all cases worldwide. Of those, 15,000 cases were multidrug-resistant, with a mortality rate of 42,000 people [1]. The incidence and prevalence of central nervous system-TB (CNS-TB) are unknown but roughly account for 1–10% of all TB cases [2–4]. It is generally acknowledged that TB bacilli transmit hematogenously to the central nervous system (CNS). To control the infection, granuloma (Rich foci) form around the bacilli; when these foci burst into the subarachnoid space, the result is a severe inflammatory response that leads to TBM [5].

*Correspondence:

Shashin N. Vyas

drshashinvyas@gmail.com

¹ Department of Neurosurgery, SMS Hospital, Jaipur, Rajasthan, India



© The Author(s) 2023. **Open Access** This article is licensed under a Creative Commons Attribution 4.0 International License, which permits use, sharing, adaptation, distribution and reproduction in any medium or format, as long as you give appropriate credit to the original author(s) and the source, provide a link to the Creative Commons licence, and indicate if changes were made. The images or other third party material in this article are included in the article's Creative Commons licence, unless indicated otherwise in a credit line to the material. If material is not included in the article's Creative Commons licence and your intended use is not permitted by statutory regulation or exceeds the permitted use, you will need to obtain permission directly from the copyright holder. To view a copy of this licence, visit http://creativecommons.go/licenses/by/4.0/.

a tuberculous lesion.

Interferon-gamma (IFN-gamma) and tumor necrosis factor-alpha (TNF-alpha) are crucial mediators in these

occurrences. The clinical manifestations of TBM are

chiefly due to this inflammation, and hence, dexametha-

sone is useful as an adjuvant in TBM but not in tuberculoma. [6] Tubercular meningitis and tuberculomas

are the two most important clinical manifestations, the result of the hematogenous dissemination of M. tuber-

culosis. The potentially fatal condition known as intrac-

ranial tuberculoma is difficult to identify clinically and radiologically, and it frequently resembles other expan-

sive lesions. [7, 8]Hence, this case becomes important as the preoperative investigations suggested a malignant

lesion, whereas post-operative histopathology confirmed

Case presentation

The patient was a 65-year-old Indian woman from Rajasthan with no previous medical history. She came to us with a progressive severe headache and an episode of sudden loss of consciousness and seizures from which she recovered spontaneously. The local hospital, a referral center, ordered an MRI that showed a large right parietal mass lesion with associated vasogenic edema and mass effect, and midline shift. The patient was alert, oriented to place and person, with a Glasgow score of 15/15 isochoric and isoreactive pupils with no evidence of any focal deficit. Muscle strength of 5/5 was seen in all four limbs. She had no associated comorbidities and the blood picture was normal. A metastatic lesion or a high-grade glioma were thought to be the possibilities. No evidence of a primary lesion or primary tubercular origin was seen in the preoperative workup. A cortical-subcortical lesion was found during craniotomy and gross total excision was done. The pathology department then observed granulomatous inflammation in the excised tissue and on ZN staining Tuberculosis was confirmed. The postoperative period was uneventful and she was started on Anti tubercular treatment according to the Revised National Tuberculosis control program (Figs. 1, 2).

Discussion

CNS tuberculosis is very common in the Indian subcontinent. CNS TB need not always manifest as a sequela of pulmonary TB. Less than 5% of patients with pulmonary TB develop CNS TB and not all patients with CNS TB have pulmonary TB. Lin et al. in their series observed that only 3% of pulmonary TB patients had extrapulmonary TB, and only 19.6% of these patients had pulmonary TB [9]. Interestingly, pulmonary TB is more common among males, whereas extrapulmonary TB affects females more

Fig. 2 Shows Langerhans cells with lymphocytic infiltration s/o tuberculosis

often. CNS TB spares no age group but immunocompromised individuals are at a higher risk. [10] Cortical lesions may present with seizures, large conglomerate lesions may present with raised ICP, and focal deficits, and Infratentorial tuberculomas may present with brainstem syndromes, cerebellar symptoms, multiple cranial nerve palsies, and long tract signs. Seizures in IT could be early (<1 month) or delayed (>1 month). Early seizures are usually due to meningeal irritation, whereas delayed seizures are primarily due to tuberculoma, hyponatremia, or infarct. If the tuberculoma is big and situated in a non-eloquent region of the brain, features of elevated ICP without localizing impairments may be visible. In the absence of tubercular meningitis or pulmonary tuberculosis, intracranial tuberculomas (IT) and tubercular abscesses (TA) can develop. It is difficult to distinguish tuberculomas and tubercular abscesses in these patients from other common mass lesions and pyogenic/fungal abscesses. CSF analysis and imaging findings are often equivocal in most patients with IT and TA and diagnostic

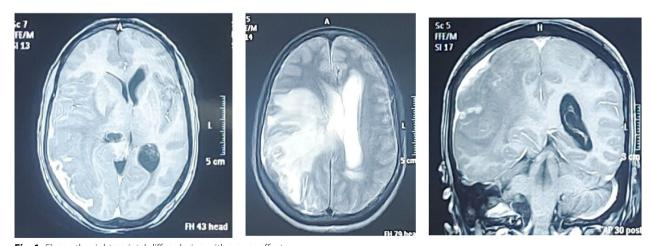

Fig. 1 Shows the right parietal diffuse lesion with a mass effect

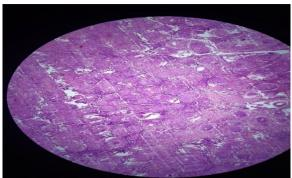

confirmation may require histological or microbiological proof. Performing surgery for tissue diagnosis in deepseated, eloquent area lesions and patients with other morbidities is challenging.

In this case, surgery was undertaken assuming it was a malignant tumor even though there were no clinical or radiological signs of tuberculoma and it was later identified on histopathology to be tuberculoma. This case serves as an example of the nonspecific cerebral tuberculoma presentation. To diagnose cerebral tuberculosis, one should consider this, especially in nations like India where tuberculosis incidence is high. The lesion at the cerebral parenchyma or meninges level may become active years after the infection.

Conclusion

Many times, intracranial lesions are thought to be malignant and are removed surgically. Even in the absence of pulmonary symptoms, the possibility of CNS tuberculosis should always be kept open, particularly in a country like India where tuberculosis prevalence is so high. Using ZN staining and CSF culture to commence ATT quickly and minimize morbidity is best.

Abbreviations

CNS	Central nervous system
ТВ	Tuberculosis
TBM	Tuberculous meningitis
ZN	Ziehl Neelsen
IT	Intracranial tuberculoma
TA	Tubercular abscess
ATT	Antitubercular treatment
CSF	Cerebro spinal fluid
MRI	Magnetic resonance Imaging

Acknowledgements

Not Applicable

Author contributions

SV collected the data and wrote the manuscript and JS did the proofreading and advised on corrections.

Funding

Not Applicable.

Availability of data and material

Not Applicable.

Declarations

Ethics approval and consent to participate Not Applicable.

Consent for publication

Consent for publication from the patient's guardians was taken.

Competing interests

The authors declare that they have no competing interests.

Received: 30 March 2023 Accepted: 17 June 2023 Published online: 31 August 2023

References

- 1. Global tuberculosis report 2017. Geneva: World Health Organization. License: CC BY-NC- SA 3.0 IGO. 2017
- Garcia-Monco JC. Central nervous system tuberculosis. Neurol Clin. 1999;17(4):737–59.
- Blackwood W, et al editors. Greenfield's neuropathology. 2d ed. Baltimore: Williams & Wilkins; 1963.
- Garg RK. Classic diseases revisited: tuberculosis of the central nervous system. Postgrad Med J. 1999;75(881):133–40.
- Be N, Kim K, Bishai W, Jain S. Pathogenesis of Central Nervous system tuberculosis. Curr Mol Med. 2009;9(2):94–9.
- Green JA, Dholakia S, Janczar K, et al. Mycobacterium tuberculosisinfected human monocytes down-regulate microglial MMP-2 secretion in CNS tuberculosis via TNFα, NFκB, p38, and caspase 8 dependent pathways. J Neuroinflammation. 2011;8(1):46. https://doi.org/10.1186/ 1742-2094-8-46.
- Brismar J, Hugosson C, Larsson SG, Lundstedt C, Nyman R. Imaging of tuberculosis. Acta Radiol. 1996;37(3P2):496–505.
- Danziger J, Bloch S, Cremin BJ, Goldblatt M. Cranial and intracranial tuberculosis. S Afr Med J. 1976;50:1403–5.
- Lin JN, Lai CH, Chen YH, et al. Risk factors for extra-pulmonary tuberculosis compared to pulmonary tuberculosis. Int J Tuberc Lung Dis. 2009;13(5):620–5.
- 10. Whiteman ML. Neuroimaging of central nervous system tuberculosis in HIV-infected patients. Neuroimaging Clin N Am. 1997;7(2):199–214.

Publisher's Note

Springer Nature remains neutral with regard to jurisdictional claims in published maps and institutional affiliations.

Submit your manuscript to a SpringerOpen[®] journal and benefit from:

- Convenient online submission
- ► Rigorous peer review
- Open access: articles freely available online
- High visibility within the field
- Retaining the copyright to your article

Submit your next manuscript at > springeropen.com